Check for updates

OPEN ACCESS

EDITED BY Leonardo Roever, Federal University of Uberlandia, Brazil

REVIEWED BY Motoshi Takao.

Mie University, Japan Michael Costanza, Upstate Medical University, United States

*CORRESPONDENCE Ziming Wan wanziming-001@163.com

[†]These authors have contributed equally to this work

SPECIALTY SECTION

This article was submitted to General Cardiovascular Medicine, a section of the journal Frontiers in Cardiovascular Medicine

RECEIVED 27 May 2022 ACCEPTED 04 July 2022 PUBLISHED 27 July 2022

CITATION

Chen B, Lai Q, Fedally S and Wan Z (2022) Migration of covered stents in thoracic central vein obstruction procedures in patients with hemodialysis: Case report and literature review. *Front. Cardiovasc. Med.* 9:954443. doi: 10.3389/fcvm.2022.954443

COPYRIGHT

© 2022 Chen, Lai, Fedally and Wan. This is an open-access article distributed under the terms of the **Creative Commons Attribution License** (CC BY). The use, distribution or reproduction in other forums is permitted, provided the original author(s) and the copyright owner(s) are credited and that the original publication in this journal is cited, in accordance with accepted academic practice. No use, distribution or reproduction is permitted which does not comply with these terms.

Migration of covered stents in thoracic central vein obstruction procedures in patients with hemodialysis: Case report and literature review

Bo Chen^{1†}, Qiquan Lai^{2†}, Swalay Fedally³ and Ziming Wan^{2*}

¹Department of Ultrasonography, The First Affiliated Hospital of Chongqing Medical University, Chongqing, China, ²Department of Nephrology, The First Affiliated Hospital of Chongqing Medical University, Chongqing, China, ³Department of Nephrology, SSRN Hospital, Mauritius, Mauritius

Objective: The objective of the study is to present a case of hemodialysis in which the covered stent that had migrated into the right ventricle was retrieved by exploratory thoracotomy, and to review the literature on the diagnosis and treatment of stent migration in thoracic central vein obstruction (TCVO) procedures for hemodialysis patients.

Method: A systematic search of the PubMed database was performed to identify clinical presentations, imaging strategies, stent types, and treatment modalities for stent migration in hemodialysis patients.

Results: A total of 14 case reports on stent migration in TCVO procedures for hemodialysis patients were included and analyzed. Ten cases included migration to the cardiac chambers and the remainder migration to the pulmonary artery. The common symptoms of stent migration in TCVO procedures are reported to be chest pain and dyspnea, while three of the cases studied involved no symptoms. Echocardiography, chest X-ray, and computed tomography are the commonly used methods for the diagnosis of stent migration and identification of the precise positioning of the stent. Stent migration to the right subclavian or innominate veins was the most prevalent case (seven cases). All were bare stents. Seven cases involved retrieval by interventional surgery, while four cases involved retrieval by open heart surgery. However, there were three cases in which the "wait-and-see" approach was adopted since the patients were asymptomatic.

Conclusions: Stent migration in TCVO procedures is a rare but extremely serious complication. The causes are not fully understood. The current treatment strategies include interventional surgery, open heart surgery, and the "wait-and-see" approach.

KEYWORDS

stent displacement, stent migration, hemodialysis, literature review, thoracic central vein obstruction

Introduction

Thoracic central vein obstruction (TCVO) is a common complication that occurs with prolongation of the survival time of hemodialysis patients, and it seriously affects the function of vascular access or the quality of hemodialysis (1– 3). Percutaneous transluminal angioplasty (PTA) is the first treatment option for TCVO, while other possible treatment options include percutaneous transluminal vascular stent placement. Intravascular stents provide a useful and safe means for preventing recurrent stenosis or occlusion and ensuring patency in TCVO (4–6). However, stent utilization entails a number of inherent complications including stent fracture, stent migration, infection, and in-stent stenosis (7).

Stent migration is a rare complication, with the incidence reported to be as low as 2%–3% (8–10). However, stent migration in TCVO procedures could result in serious consequences including cardiac perforation, pericardial tamponade, pulmonary embolism, tricuspid valve regurgitation, and heart failure (11). To the best of our knowledge, only a few studies have reviewed the characteristics of the cases of stent migration in TCVO procedures, especially those pertaining to cases of covered stent migration. Therefore, this study presents a new case of the procedure on a 65-year-old man in whom the covered stent located at the confluence of the right subclavian and innominate veins migrated to the right ventricle following stent placement and resulted in acute tamponade, and a review of the published literature on previously reported cases.

Case report

A 65-year-old male had been undergoing hemodialysis with an arteriovenous fistula placed on his right wrist for 11 years. He was transferred to our hospital with a main complaint of swelling of the right hand, and he had experienced high venous pressure with no clear cause around 4 months earlier. The patient had a history of right internal jugular vein catheterization. The digital subtraction angiography (DSA) examination revealed stenosis at the confluence of the right subclavian vein and the innominate vein (Figure 1a). A 13.5×60 -mm covered stent (Fluency Plus, Bard, United States) had to be used for the stenosis following PTA because of significant elastic recoiling of the lesion. Following this, no residual stenosis or intimal tear was observed, and the stenosis was relieved (Figure 1b). However, 1 h later, the patient experienced chest pain without a clear cause accompanied by pallor, sweating, irritability, nausea, and vomiting.

On physical examination, the heart rate recorded was 115 times/min, respiratory rate was 26 times/min, and blood pressure was 81/55 mmHg. Cyanosis of the lip and low heart sounds were detected. Following an echocardiography examination, pericardial effusion and a stent in the right atrium

and ventricle were identified (Figure 1c). It was deemed that the stent had fallen to the right side of the heart, which led to pericardium tamponade.

Pericardiocentesis was then immediately conducted under the guidance of ultrasound, with 270 ml of pericardial effusion extracted, and the patient's symptoms were relieved. The thoracotomy and transesophageal echocardiography procedures indicated that the stent had migrated to the right ventricle (Figure 1d) with its tail located at the convergence of the inferior vena cava (IVC) and the right atrium. No mural thrombus was found in the right atrium or the right ventricle, while only a small number of hematomata were found at the convergence of the IVC and the right atrium after the heart was exposed. The right atrium was opened, and it was clear that the tail of the covered stent was inserted into the wall of the right atrium (Figure 1e) and was close to the convergence of the IVC. The other side of the covered stent floated in the right ventricle across the tricuspid valve. The covered stent was successfully retrieved (Figure 1f), and the crevasse at the convergence of the IVC was repaired. The patient recovered successfully and resumed normal hemodialysis.

Literature review

Methods

A PubMed search of literature published from 1975 to February 2022 was conducted along with a bibliographic search of published articles to identify clearly documented cases of stent migration in TCVO procedures for hemodialysis patients. All available data were reviewed including in terms of clinical presentation, imaging strategy, stenttype, and treatment.

Results

A total of 14 case reports on stent migration in TCVO procedures for hemodialysis patients were included and analyzed. Ten of the cases (12–21) involved migration to the cardiac chambers (Table 1), while the remainder (22–25) involved migration to the pulmonary artery (Table 2). The common symptoms of stent migration in TCVO procedures were reported to be chest pain and dyspnea. However, three of the studied cases (19, 23, 25) involved no symptoms.

In terms of imaging strategies, echocardiogram, chest X-ray, and computed tomography examinations were the commonly used methods for the diagnosis of stent migration and identification of the precise positioning of the stent. There were seven cases of stent migrating to the right subclavian or innominate veins, four cases of migration to the superior vena cava (SCV), and three cases of migration to the left innominate

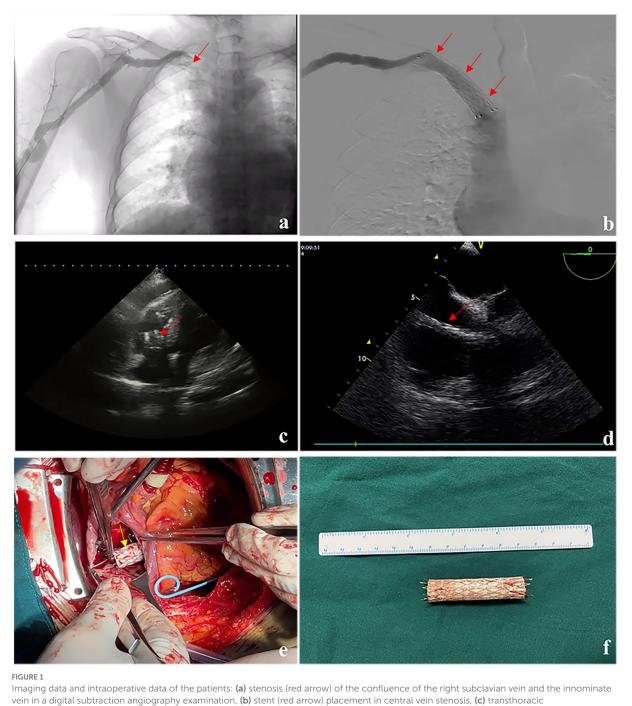

echocardiography showing pericardial effusion and a stent (red arrow) in the right ventricle, (d) transcophageal echocardiography indicating a segment of stent migration (red arrow) in the right ventricle, (e) the tail of the stent (yellow arrow) was found to have been inserted into the atrial wall during the operation, and (f) a retrieved covered stent.

vein. All were bare stents, and no covered stent migration was reported.

In terms of treatment strategy, seven cases involved retrieval by interventional surgery with the help of a snare, and the stent ultimately had to be surgically retrieved from the groin by opening the femoral vein or expanding the stent with the help of a balloon to immobilize it in the wall of the femoral vein. Four cases involved retrieval by open heart surgery, including two cases in which retrieval by interventional surgery had failed (15, 18). However, in

TABLE 1	Clinical and technical aspects of	of 11 patients with	misplaced or dislodged	I stents in the cardiac chambers.
---------	-----------------------------------	---------------------	------------------------	-----------------------------------

Author	Year	Age	sex	Onset timing (hour, day, month)	Clinical presentation	Imaging strategies	Location of lesion	Size of stent	Stent type	Retrieval technique	Position of stent migration
Kaneko et al. (12)	2008	78	М	2 days later	General fatigue and bradycardia	Echocardiogram	Left innominate vein	10 mm × 39 mm	Wallstent	Snaring stent directory and implanted it in the iliac vein	Right ventricle
Poludasu et al. (13)	2008	74	М	1 year later	Chest pain	Echocardiogram	Superior vena cava	$14\mathrm{mm} imes 60\mathrm{mm}$	Nitinol symphony	Open heart surgery	Right ventricle
Bagul et al. (14)	2008	78	F	14 days later	Not description	Chest X-ray	Superior vena cava	$10\mathrm{mm} imes 46\mathrm{mm}$	Wallstent	Snaring stent directory and surgically removal from the groin	Right atrium
Kang et al. (15)	2011	40	М	Immediately	Dyspnea on exertion	Echocardiogram	Right subclavian vein	$14\mathrm{mm} imes 60\mathrm{mm}$	Zilver	Open heart surgery	Right ventricle
Bani-Hani et al. (16)	2012	88	F	4 h later	Retrosternal chest pain	Echocardiogram	Junction of the right subclavian and innominate veins	$12\mathrm{mm} imes 40\mathrm{mm}$	Protégé	Retrieval via the right common femoral vein with a snare	Right ventricle
Daprati et al. (17)	2012	72	Not know	Not description	Not description	Echocardiogram	Right subclavian vein	Possibly 12 mm× 60 mm	Wallstent	Snaring stent directory and surgically removal from the groin	Right atrium
Cohen et al. (18)	2012	88	F	4 months later	Not description	Chest X-ray and echocardiogram	Left innominate vein	$15\mathrm{mm} imes 40\mathrm{mm}$	Wallstent	Open heart surgery	Right ventricle
Khaddash et al. (19)	2016	56	F	Not description	No symptom	Echocardiogram	Right subclavian vein	Not know	Not know	Wait-and-see	Right atrium
Vijayvergiya et al. (20)	2020	42	F	Not description	Not description	Echocardiogram	Superior vena cava	$16\mathrm{mm} imes 60\mathrm{mm}$	Wallstent	Another stent was deployed from the SVC to the inferior vena cava	Right atrium
Khazi et al. (21)	2021	37	F	4 h later	Shortness of breath with central chest pain	Echocardiogram and computed tomographic	Superior vena cava	Not know	Not know	Open heart surgery	Right atrium

TABLE 2	Clinical and technical aspects of four patients with misplaced or dislodged stents in the pulmonary artery.	

Author	Year	Age	sex	Onset timing (hour, day, month)	Clinical presentation	Imaging strategies	Location of Lesion	Size of stent	Stent type	Retrieval technique	Position of stent migration
Gray et al. (22)	1994	79	F	Immediately	No description	Chest X-ray	Right subclavian and innominate veins	30 mm	Palmaz	Balloon-assiated reposition, snaring stent and deployment to the iliac vein	Left pulmonary artery
Sharma et al. (23)	2002	70	М	4 months later	No symptom	Chest X-ray	Right subclavian vein	12 mm	Wallstent	Wait-and-see	Right pulmonary artery
Sugahara et al. (24)	2012	36	М	Immediately	No description	Digital subtraction angiography	Right innominate vein	$7\mathrm{mm} imes 40\mathrm{mm}$	SMART	Balloon-assiated reposition, snaring stent and deployment to the femoral vein, and surgically removal from the groin	Left pulmonary artery
Kakisis et al. (25)	2014	83	М	1 day later	No symptom	Chest X-ray and computed tomography	Left innominate vein	10mm imes38mm	Omnilink	Wait-and-see	Left lower lobe Pulmonary artery

three cases, the "wait-and-see" approach was adopted since the patients were asymptomatic.

Discussion

Nowadays, the use of stent placement to enhance the patency rate of vascular access in hemodialysis patients has been increasing, especially in terms of TCVO (26). As such, the occurrence rate of stent migration is likely to increase (8–10). A total of 14 reports on stent migration in TCVO procedures were identified and reviewed. All the reviewed cases involved the use of bare stents. This study presents the first report on covered stent migration in TCVO procedures for hemodialysis patients.

Comparison with previous studies

To the best of our knowledge, this is the first study to review the literature related to stent migration in TCVO procedures for hemodialysis patients. Only one previous study involved a review of 29 case reports and two short case series of venous stent migration; it detailed 54 events of venous stent migration (27). Here, the authors reported the treatment strategies of all cases and preliminarily analyzed the cause of stent migration. However, the causes and differences among the cases of central venous stent migration in hemodialysis patients have not yet been discussed independently.

Hemodialysis patients have certain particularities in terms of different hemodynamics for the establishment of vascular access. In addition, previous researchers have not discussed the advantages and disadvantages of various treatments in-depth or have subsequently provided recommendations.

Causes of stent migration

Stent migration can be caused by multiple factors including positional distinctiveness of the venous stent, hemodynamics, properties of the stent, and improper selection of stent (7). In addition, the diameter of the central vein gradually increases as it gets closer to the heart, and it also changes with respiratory movement (10). In terms of self-expanding stent deployment, if prior pre-dilation of a stenotic segment is a risk factor remains debatable (28, 29). These causes were confirmed by a review of the literature.

First, most of the stents in the reported cases were located in the right subclavian vein or the right innominate vein (15–17, 19, 22–24). In our opinion, this was a result of the particularity of the anatomical position of the confluence of the right subclavian vein and the right innominate vein, with the larger angle at almost 90°, meaning it was more likely to migrate compared with other positions.

Second, it can be difficult to select the correctly sized stent, since the expansion of the vein occurs far more easily than that of the artery. This is particularly true in the case of hemodialysis patients, with the central vein more likely to expand and distort in the process of arterialization of the central vein due to the vascular access, while its shape is subjected to respiratory motion and external compression from surrounding structures since this vein is more pliable (30). This phenomenon leads to some difficulties in terms of the accuracy of measurement, with venography examinations potentially mischaracterizing venous stenosis. As such, interventionalists have recommended the deployment of an oversized stent graft with a diameter of between 18 and 22 mm (31). However, no case in which such an oversized stent was adopted is reported in the existing literature, likely because an oversized stent may more easily stimulate intimal hyperplasia.

Third, the length of the stent should cover the lesion with at least 10 mm free at both the proximal and the distal directions to the lesion, with 60% of the stent ideally located at the distal end of the lesion and 40% at the proximal end to avoid the migration of the stent toward the latter end due to extrusion (31, 32). However, it can prove difficult to implant the stent for TCVO in hemodialysis patients using the above principle, especially for lesions of the subclavian or innominate vein,, since covering up important branch veins such as the cephalic vein arch and jugular vein must often be avoided. In addition, the abovementioned reasons may be causes of stent migration within a few hours both in our case study and in previously reported cases.

Treatment strategies

The treatment strategies for the stent migration in TCVO procedures include retrieval by interventional surgery, surgical removal, and "leave it alone" and "wait-and-see" approaches. Interventional surgery includes extracting the stent to the femoral vein using a "gooseneck" device, opening the femoral vein, and retrieving the stent or the implanted stent in the vein with optimally sized balloon inflation. However, in the case of stent migration to the pulmonary artery, the better option may be to withdraw the stent by balloon-assisted reposition. There was also one case in which the stent was immobilized with another stent from the SVC to the IVC through the migrated right atrial stent using the bridging stent technique (20).

The literature review revealed that the success rate of interventional surgery for retrieving a migrated stent is high, and that this is the first option for most cases. However, in two cases, the attempt to retrieve the migrated stent using a gooseneck device failed, but the retrieval was ultimately achieved by surgical thoracotomy (15, 18). In terms of open heart surgery, this can present an important and effective means in certain situations. In our case study, the thoracotomy method was adopted to retrieve the migrated stent based on the characteristics of the

fluency stent. Specifically, it was deemed that the interventional procedure carries a high risk of vessel wall or heart perforation since the tip of the stent was extremely sharp, which was also confirmed during the operation. The "wait-and-see" approach was also adopted for a small number of asymptomatic patients (19, 23, 25). However, the long-term prognosis of the cases was not clear.

Limitations

The current study involved several limitations. First, the risk of publication bias was strong given the paucity of reported data. In addition, since many migration events are potentially asymptomatic, the possibility that stent migration may not have been reported was high, meaning the sample size was comparatively small. Second, while by literature review and through our own clinical experience the causes of stent migration were discussed, it proved difficult to identify an appropriate method with which to verify them. Third, while various treatment options were discussed and analyzed, there exists no definitive evidence of their safety and effectiveness.

Future research directions

More accurate assessment of the thoracic central vein and further guidance for selection of an appropriately sized stent are key points for future research. The recent years have witnessed an increase in the use of intravascular ultrasound in venous applications as endovascular therapy for central venous diseases since it is more sensitive in terms of detecting and characterizing stenotic diseases and assessing the intraluminal parameters of the central vein (30). A number of studies have reported its application, with remarkable effect, in the treatment of central venous disease in dialysis patients (33-35). However, further prospective randomized controlled trials are required for verification. Additionally, while PTA and stent placement are, at present, the most favorable options for TCVO procedures in hemodialysis patients, both involve certain limitations including obstruction of important branches and stent migration. As such, better treatment options for TCVO must be explored in the future. A number of studies have reported that first rib resection has excellent assisted primary and secondary patency rates when combined with endovascular techniques for the treatment of TCVO at the thoracic outlet in hemodialysis patients (36, 37).

Conclusion

In TCVO procedures, stent migration is a rare but extremely serious complication. The causes are not yet fully understood, and the current treatment strategies include interventional surgery, open heart surgery, and the "wait-and-see" approach.

Data availability statement

The original contributions presented in the study are included in the article/supplementary material, further inquiries can be directed to the corresponding author.

Author contributions

SF was responsible for polishing the language of manuscript. All authors contributed to the article and approved the submitted version.

Funding

This work was supported by Science-Health Joint Medical Research Project of Chongqing (Number: 2020FYYX064).

Acknowledgments

We thank Medjaden Inc. for the scientific editing of this manuscript.

Conflict of interest

The authors declare that the research was conducted in the absence of any commercial or financial relationships that could be construed as a potential conflict of interest.

Publisher's note

All claims expressed in this article are solely those of the authors and do not necessarily represent those of their affiliated organizations, or those of the publisher, the editors and the reviewers. Any product that may be evaluated in this article, or claim that may be made by its manufacturer, is not guaranteed or endorsed by the publisher.

References

1. Lok CE, Huber TS, Lee T, Shenoy S, Yevzlin AS, Abreo K, et al. KDOQI clinical practice guideline for vascular access: 2019 update. *Am J Kidney Dis.* (2020) 75(4 Suppl 2):S1–164. doi: 10.1053/j.ajkd.2019.12.001

2. Agarwal AK. Central vein stenosis. Am J Kidney Dis. (2013) 61:1001–15. doi: 10.1053/j.ajkd.2012.10.024

3. Aru RG, Chishti EA, Alagusundaramoorthy SS, Gurley JC, Endean ED. The inside-out technique is safe and effective for thoracic central venous obstruction. *J Vasc Surg Venous Lymphat Disord*. (2022). S2213-333X(22)00191-3. doi: 10.1016/j.jvsv.2022.03.012. [Epub ahead of print].

4. Andrawos A, Saeed H, Delaney C, A. systematic review of venoplasty versus stenting for the treatment of central vein obstruction in ipsilateral hemodialysis access. *J Vasc Surg Venous Lymphat Disord.* (2021) 9:1302–11. doi: 10.1016/j.jvsv.2021.02.014

5. Gunther RW, Vorwerk D, Bohndorf K, Klose KC, Kistler D, Mann H, et al. Venous stenoses in dialysis shunts: treatment with self-expanding metallic stents. *Radiology*. (1989) 170:401–5. doi: 10.1148/radiology.170.2.2521397

6. Aruny JE, Lewis CA, Cardella JF, Cole PE, Davis A, Drooz AT, et al. Quality improvement guidelines for percutaneous management of the thrombosed or dysfunctional dialysis access. Standards of Practice Committee of the Society of Cardiovascular & Interventional Radiology. *J VascIntervRadiol.* (1999) 10:491–8. doi:10.1016/S1051-0443(99)70071-0

7. Sequeira A. Stent migration and bail-out strategies. J Vasc Access. (2016) 17:380–5. doi: 10.5301/jva.5000585

8. Slonim SM, Dake MD, Razavi MK, Kee ST, Samuels SL, Rhee JS, et al. Management of misplaced or migrated endovascular stents. *J Vasc IntervRadiol.* (1999) 10:851–9. doi: 10.1016/S1051-0443(99)70127-2

9. Gabelmann A, Kramer SC, Tomczak R, Gorich J. Percutaneous techniques for managing maldeployed or migrated stents. *J Endovasc Ther.* (2001) 8:291–302. doi: 10.1177/152660280100800309

10. Dashkoff N, Blessios GA, Cox MR. Migration of covered stents from hemodialysis A-V access to the pulmonary artery: percutaneous stent retrieval and procedural trends. *Catheter Cardiovasc Interv.* (2010) 76:595–601. doi: 10.1002/ccd.22553

11. Yankov G, Petkov R, Mekov E, Petrov D. Migration of bare-metal stent placed in the right iliac vein into the right pulmonary artery. *Ann Thorac Surg.* (2020) 110:e205–7. doi: 10.1016/j.athoracsur.2019.12.087

12. Kaneko K, Hirono O, Yuuki K, Tamura H, Ishino M, Daidouji H, et al. Complete atrioventricular block due to venous stent migration from innominate vein to right ventricle: a case report. *J Cardiol.* (2009) 53:453–7. doi: 10.1016/j.jjcc.2008.09.001

13. Poludasu SS, Vladutiu P, Lazar J. Migration of an endovascular stent from superior vena cava to the right ventricular outflow tract in a patient with superior vena cava syndrome. *Angiology.* (2008) 59:114–6. doi: 10.1177/0003319707304877

14. Bagul NB, Moth P, Menon NJ, Myint F, Hamilton G. Migration of superior vena cava stent. J Cardiothorac Surg. (2008) 3:12. doi: 10.1186/1749-8090-3-12

15. Kang W, Kim IS, Kim JU, Cheon JH, Kim SK, Ko SH, et al. Surgical removal of endovascular stent after migration to the right ventricle following right subclavian vein deployment for treatment of central venous stenosis. *J Cardiovasc Ultrasound.* (2011) 19:203–6. doi: 10.4250/jcu.2011.19.4.203

16. Bani-Hani S, Showkat A, Wall BM, Das P, Huang L, Al-Absi AI. Endovascular stent migration to the right ventricle causing myocardial injury. *Semin Dial.* (2012) 25:562–4. doi: 10.1111/j.1525-139X.2011.01039.x

17. Daprati A, Generali T, Arlati F, Agrifoglio M. Migration of endovascular stent to the right atrium in dialysis patient. *Asian Cardiovasc Thorac Ann.* (2012) 20:608–9. doi: 10.1177/0218492311435685

18. Cohen MH, Kyriazis DK. Wallstent migration into the right ventricle causing severe tricuspid regurgitation and right ventricular perforation. *Tex Heart Inst J.* (2012) 39:271–2.

19. Khaddash I, Hawatmeh A, Dayrit-Demetillo C, Hamdan A. Migrated subclavian venous stent into the right atrium. *J Cardiovasc Ultrasound*. (2016) 24:251–2. doi: 10.4250/jcu.2016.24.3.251

20. Vijayvergiya R, Kanabar K, Kaushal S, Lal A, Krishnan S. Endovascular treatment of a migrated superior vena cava stent in the right atrium. *J Invasive Cardiol.* (2020) 32:E168–9.

21. Khazi FM, Alhashimi SBE, Majthoob MY, Saleh A, Al-Sibaie A, Aljassim O. Multiple migrated superior vena cava stents with cardiac injury - a stepwise open cardiotomy strategy to mitigate potential fatality. *J Saudi Heart Assoc.* (2021) 33:317–20. doi: 10.37616/2212-5043.1281

22. Gray RJ, Dolmatch BL, Horton KM, Romolo JL, Zarate AR. Migration of Palmaz stents following deployment for venous stenoses related to hemodialysis access. J VascIntervRadiol. (1994) 5:117–20. doi: 10.1016/S1051-0443(94)71466-4

23. Sharma AK, Sinha S, Bakran A. Migration of intra-vascular metallic stent into pulmonary artery. *Nephrol Dial Transplant.* (2002) 17:511. doi: 10.1093/ndt/17.3.511

24. Sugahara T, Nakashima K, Suzuki R, Hagio K, Azuma M, Ito K, et al. Percutaneous removal of a fully expanded SMART stent from the pulmonary artery using various adjunctive techniques. *Jpn J Radiol.* (2012) 30:688–92. doi: 10.1007/s11604-012-0109-0

25. Kakisis JD, Vassilas K, Antonopoulos C, Sfyroeras G, Moulakakis K, Liapis CD. Wandering stent within the pulmonary circulation. *Ann Vasc Surg.* (2014) 28:1932.e9–12. doi: 10.1016/j.avsg.2014.06.074

26. Yevzlin A, Asif A. Stent placement in hemodialysis access: historical lessons, the state of the art and future directions. *Clin J Am Soc Nephrol.* (2009) 4:996–1008. doi: 10.2215/CJN.04040808

27. Sayed MH, Salem M, Desai KR, O'Sullivan GJ, Black SA. A review of the incidence, outcome, and management of venous stent migration. J Vasc Surg Venous LymphatDisord. (2022) 10:482–90. doi: 10.1016/j.jvsv.2021.07.015

28. Entwisle KG, Watkinson AF, Reidy J. Case report: migration and shortening of a self-expanding metallic stent complicating the treatment of malignant superior vena cava stenosis. *Clin Radiol.* (1996) 51:593-5. doi: 10.1016/S0009-9260(96)80144-9

29. El Feghaly M, Soula P, Rousseau H, Chaiban F, Otal P, Joffre F, et al. Endovascular retrieval of two migrated venous stents by means of balloon catheters. J Vasc Surg. (1998) 28:541–6. doi: 10.1016/S0741-5214(98)70142-9

30. Li X, D'Amico G, Quintini C, Uso TD, Gadani S, Romero-Marrero C, et al. Intravascular ultrasound in the diagnosis and treatment of central venous diseases. *Vasa.* (2021) 50:2–10. doi: 10.1024/0301-1526/a000914

31. Taylor JD, Lehmann ED, Belli AM, Nicholson AA, Kessel D, Robertson IR, et al. Strategies for the management of SVC stent migration into the right atrium. *Cardiovasc Intervent Radiol.* (2007) 30:1003–9. doi: 10.1007/s00270-007-9 109-3

32. Uberoi R. Quality assurance guidelines for superior vena cava stenting in malignant disease. *Cardiovasc Intervent Radiol.* (2006) 29:319–22. doi: 10.1007/s00270-005-0284-9

33. McFall RG, Lu T. Application of intravascular ultrasound in end-stage renal patients with central venous occlusive disease. *Methodist Debakey Cardiovasc J.* (2018) 14:196–9. doi: 10.14797/mdcj-14-3-196

34. de Graaf R, van Laanen J, Peppelenbosch N, van Loon M, Tordoir J. The value of intravascular ultrasound in the treatment of central venous obstructions in hemodialysis patients. *J Vasc Access.* (2016) 17(Suppl 1):S12–5. doi: 10.5301/jva.5000536

35. Patel D. Intravascular ultrasound imaging for the optimization of dialysis access interventions. *J Vasc Access*. (2020) 1129729820901617. doi: 10.1177/1129729820901617. [Epub ahead of print].

36. Uceda PV, Feldtman RW, Ahn SS. Long-term results and patient survival after first rib resection and endovascular treatment in hemodialysis patients with subclavian vein stenosis at the thoracic outlet. *J Vasc Surg Venous LymphatDisord.* (2022) 10:118–24. doi: 10.1016/j.jvsv.2021.05.002

37. Lim S, Alarhayem AQ, Rowse JW, Caputo FJ, Smolock CJ, Lyden SP, et al. Thoracic outlet decompression for subclavian venous stenosis after ipsilateral hemodialysis access creation. *J Vasc Surg Venous Lymphat Disord*. (2021) 9:1473–8. doi: 10.1016/j.jvsv.2021.02.010